Immunohistochemical Analysis of Inflammatory Rheumatoid Synovial Tissues Using Anti-Human Podoplanin Monoclonal Antibody Panel

Tomoto Suzuki,¹ Yuya Takakubo,¹ Hiroharu Oki,¹ Xing Liu,¹ Ryusuke Honma,¹ Yasushi Naganuma,¹ Stuart B. Goodman,² Mika K. Kaneko,³ Yukinari Kato,^{3,4} and Michiaki Takagi¹

Podoplanin (PDPN) is a transmembrane sialoglycoprotein, which is expressed in several normal tissues and malignant tumors. Although PDPN expression in rheumatoid arthritis (RA) has been reported, the role of PDPN in RA and other arthritic conditions has not been fully elucidated. In this study, we examined PDPN expression in inflammatory synovial tissues using an anti-human PDPN (hPDPN) monoclonal antibody (mAb) panel to select the most useful one for evaluation of synovitis. Synovial tissue samples were obtained from 11 RA patients and 9 osteoarthritis (OA) patients undergoing joint surgery. PDPN-positive cells were immunostained by a panel of PDPN mAbs (NZ-1, LpMab-3, LpMab-7, LpMab-10, LpMab-12, LpMab-13, and LpMab-17), followed by cell grading of inflammation and cell counting of PDPN-positivity by a quantitative analyzer. Immunohistochemistry showed that PDPN was markedly expressed in both macrophage-like type A and fibroblast-like type B lining cells of the hyperplastic synovial lining cell layer, and macrophages and fibroblasts in the stroma of RA. Among anti-PDPN mAbs, LpMab-12 showed the highest score. In inflammatory OA synovium, PDPN expression was also detectable. Although LpMab-12 also showed the highest score in OA, the difference was not statistically significant. The inflammatory synovitis score of RA was significantly higher than that of OA. PDPN was expressed in inflammatory lining cells and sublining stroma of RA and OA synovium. In the seven anti-hPDPN antibodies examined, LpMab-12 was the most stainable antibody for PDPN in RA synovitis. Thus, LpMab-12 for PDPN has a possible and promising specific biomarker for evaluating synovitis in RA and inflammatory OA.

Keywords: podoplanin, rheumatoid arthritis, synovitis, inflammation

Introduction

P ODOPLANIN (PDPN) is a small mucin-type transmembrane sialoglycoprotein, which is expressed in several normal tissues, including the endothelium of lymphatic vessels, type-I alveolar cells, and glomerular podocytes.⁽¹⁻⁴⁾ PDPN is also expressed by malignant tumors such as squamous cell carcinomas, glioblastomas, and osteosarcomas.⁽⁵⁻⁷⁾ In malignant tumors, PDPN is associated with tumor cell migration and cancer metastasis.⁽⁸⁾ Anti-human PDPN (hPDPN) monoclonal antibody (mAb), NZ-1, also inhibited pulmonary metastasis in an experimental metastasis model.⁽⁹⁾ Thus, it has been anticipated that anti-hPDPN antibody has the potential application for the treatment of various cancers.

Recently, marked expression of PDPN in fibroblast-like synoviocytes of the active inflammatory synovium of rheumatoid arthritis (RA) was reported. It has been suggested that PDPN can increase the migratory potential of activated fibroblast-like synoviocytes.⁽¹⁰⁾ RA is a chronic inflammatory joint disease, often leading to cartilage and bone damage, resulting in musculoskeletal disability.⁽¹¹⁾ Many anti-RA drugs, such as conventional disease-modifying antirheumatic drugs (cDMARDs), corticosteroids, and nonsteroidal anti-inflammatory drugs, have been used for their treatment. In contrast, clinical applications of antibody drugs have been spread globally and have contributed to the long-term remission of RA.^(12–17) However, resistance to present antibody drugs has been found in 20%–40% of patients with RA.^(18,19)

¹Department of Orthopaedic Surgery, Faculty of Medicine, Yamagata University, Yamagata, Japan.

²Department of Orthopaedic Surgery, Stanford University, Stanford, California.

³Department of Antibody Drug Development, Tohoku University Graduate School of Medicine, Sendai, Japan.

⁴New Industry Creation Hatchery Center, Tohoku University, Sendai, Japan.

newly mechanistic properties for the treatment of RA patients, who were resistant to preexisting antibodies, has been in strong demand.

As PDPN is markedly expressed in inflammatory synovium, it has been anticipated as a therapeutic target to control synovitis.^(10,18) However, little is known about the potential role of PDPN in inflammation and synovitis in RA patients. Recently, six new anti-hPDPN mAbs were established.^(20–25) Comparative studies for the evaluation of inflammatory synovitis using those newly developed anti-hPDPN mAbs have not been performed. Therefore, the aim of this study is to elucidate PDPN expression in inflammatory synovial tissues from surgically treated joint diseases, and to select the most useful PDPN mAb for evaluating synovitis or the degree and property of synovial inflammation.

Materials and Methods

Patients and specimens

Eleven RA patients who underwent surgery (total knee arthroplasty: 4, total hip arthroplasty: 3, wrist synovectomy: 2, total shoulder arthroplasty: 1, and metacarpophalangeal joint arthroplasty: 1) for upper and lower limb joint disease were enrolled in this study. Mean age at surgery was 56.7 years (range: 32-79 years). There were four males and seven females. Mean history of RA at surgery was 10.3 years (range: 5-19 years). Eight patients used cDMARDs. Five patients used methotrexate (mean: 9.6 mg/week, range: 6-16 mg/week). Eight patients used steroids (mean: 5.4 mg/day, range: 4–9 mg/ day). Eight patients used biologics (Etanercept: 6, Abatacept: 1, Tocilizumab: 1). Accordingly, most of the RA patients were drug-resistant. Mean C-reactive protein at surgery was 1.3 mg/ dL (range: 0.1–4.3 mg/dL). All the RA patients fulfilled the 1987 American College of Rheumatology⁽²⁶⁾ or the 2010 ACR/ European League Against Rheumatism (EULAR) Criteria for RA.⁽²⁷⁾ Synovial tissue samples were obtained at joint surgeries. Nine osteoarthritis (OA) synovial samples were collected for comparison. Mean age of the patients at surgery (total knee arthroplasty: 3, total hip arthroplasty: 6) was 70.1 years (57-82). There were three males and six females (Table 1). This study was approved by the Yamagata University Faculty of Medicine Ethics Committee (approval number: 369, December 13, 2016) and written informed consent was obtained from all the patients.

TABLE 1. CHARACTERISTICS OF RHEUMATOID ARTHRITIS PATIENTS AND OSTEOARTHRITIS PATIENTS

	RA (n=11)	OA (n=9)
Age, mean year (range)	56.7 (32-79)	70.1 (57-82)
Gender M/F	4/7	3/6
Disease duration, mean	10.3 (5–19)	
years (range)		
cDMARDs, %	72.70	—
Steroids, %	72.70	
Biologics, %	72.70	_
CRP at surgery (mg/dL),	1.3 (0.1-4.3)	
mean (range)		

cDMARDs, conventional disease-modifying antirheumatic drugs; CRP, C-reactive protein; OA, osteoarthritis; RA, rheumatoid arthritis.

Assessment of synovitis

The degree of synovitis was evaluated under a light microscope (DMD108; Leica Microsystems, Wetzlar, Germany) by hematoxylin and eosin staining and by Krenn histopathological grading system (0–9 points).⁽²⁸⁾

Immunohistochemistry

Synovial samples were fixed in 4% paraformaldehyde. Four micrometers-thick serial sections were deparaffinized in xylene and rehydrated. After blocking of endogenous peroxidase activity with 0.3% H₂O₂ in phosphate-buffered saline for 10 minutes, they were autoclaved at +121°C in citrate buffer (pH 6.0) for 20 minutes. The sections were incubated in 5% bovine serum albumin for 20 minutes to block nonspecific binding and then incubated overnight at +4°C with anti-human CD68 antibody, which can recognize heavily glycosylated 110-kDa membrane protein, and was used as a macrophage marker (5 µg/mL, Agilent Technologies Inc., Santa Clara, CA), and an anti-human CD248 antibody, which can recognize highly sialvlated cell surface type I transmembrane glycoprotein, was used as a stromal fibroblast marker⁽²⁹⁾ (0.5 µg/mL; abcam, Cambridge, MA), anti-hPDPN mAbs (NZ-1: 5 µg/mL, LpMab-3: 5 µg/mL, LpMab-7: 5 µg/mL, LpMab-10: 5µg/mL, LpMab-12: 1µg/mL, LpMab-13: 5µg/mL, LpMab-17: 1 µg/mL). After treatment with biotinylated antirat IgG antibody (Vector Laboratories, CA) or anti-mouse IgG antibody (Nichirei Biosciences, Tokyo, Japan) for 1 hour, the immunolabeling was visualized by the biotinstreptavidin-horseradish peroxidase complex (Nichirei Biosciences) and 3,3'-diaminobenzidine tetrahydrochloride (DOJINDO, Kumamoto, Japan). The sections were counterstained with hematoxylin and analyzed under a light microscope (DMD108).⁽²⁰⁾

Immunofluorescence colocalization studies

The sections were incubated with the primary antibodies, monoclonal mouse anti-human CD68 antibody (5 µg/mL; Agilent Technologies, Inc.), monoclonal rabbit anti-human CD248 antibody (0.5 µg/mL; abcam), and with a rat antihPDPN mAb (NZ-1), followed by incubation with secondary antibodies, Alexa Fluor[®] 488-conjugated goat anti-mouse IgG antibodies (Thermo Fisher Scientific, Inc., Waltham, MA), Alexa Fluor[®] 568-conjugated goat anti-rat IgG antibodies (Thermo Fisher Scientific, Inc.), Alexa Fluor 488conjugated donkey anti-rabbit IgG antibodies (Thermo Fisher Scientific, Inc.), or Alexa Fluor[®] 546-conjugated donkey anti-rabbit IgG antibodies (Thermo Fisher Scientific, Inc.) according to the manufacturer's instructions. Nuclei were counterstained with DAPI (Thermo Fisher Scientific, Inc.). The images were observed under a fluorescence digital microscope (BZ-X 710 digital microscope; Keyence, Osaka, Japan).

Quantitative histomorphometric analyses

PDPN immunopositive cells that typically inflamed synovial lining layers in both RA and OA were scanned using a BZ-X 710 digital microscope. The area of immunopositive cells per reference area was calculated digitally using BZ H3C Hybrid Cell Count Software (Keyence, Osaka, Japan).⁽³⁰⁾

Statistical analysis

Mann–Whitney U test and Kruskal–Wallis test were performed using EZR (Saitama Medical Center, Jichi Medical University, Saitama, Japan), which was a graphical user interface for R (The R Foundation for Statistical Computing, Vienna, Austria). More precisely, it was a modified version of R commander designed to add statistical functions frequently used in biostatistics. Values of p < 0.05 were considered to indicate statistical significance.

Results

In actively inflamed synovium of RA, CD68-positive (CD68⁺) macrophage-like type A lining cells and macrophage infiltrates of the sublining stroma (Fig. 1A) and

CD248-positive (CD248⁺) fibroblast-like type B lining cells and stromal fibroblasts were observed (Fig. 1B). In synovium of OA with inflammatory change, CD68⁺ macrophage-like type A lining cells and CD248⁺ fibroblast-like type B lining cells were also observed, but immunoreactivity of macrophage and fibroblast in stroma were modest (data not shown). Inflammatory synovitis scores of RA were significantly higher than for OA (Fig. 1C, RA: 7.4 ± 1.0 , OA: 4.3 ± 1.7 , p < 0.01).

Immunohistochemistry showed that PDPN was markedly expressed in the hyperplastic synovial lining layer and stromal macrophages and fibroblasts of RA (Fig. 1D–J). In OA samples with inflammatory reaction, immunoreactivity of PDPN was modestly observed in the superficial lining layer and slightly in the stromal macrophages and fibroblasts

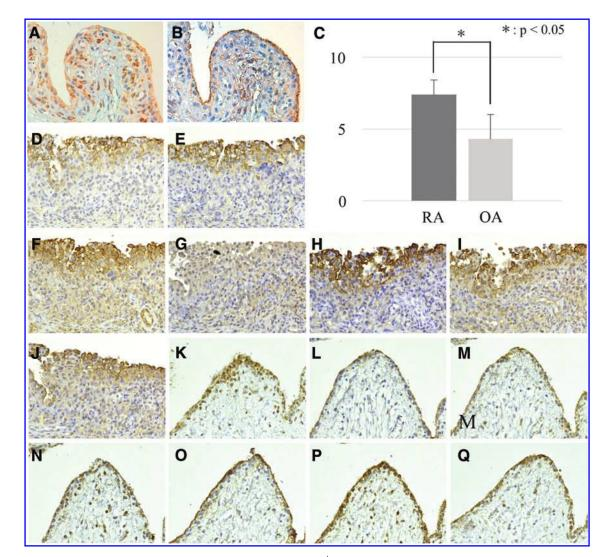

FIG. 1. Immunohistochemistry of RA synovium. (A) CD68⁺ macrophage-like type A lining cells and macrophage infiltrates of the sublining stroma were observed. (B) CD248⁺ fibroblast-like type B lining cells and fibroblasts of the stroma were also observed. (C) Inflammatory synovitis score of RA using Krenn histopathological grading system was significantly higher than that of OA (RA: 7.4 ± 1.0 , OA: 4.3 ± 1.7 , p<0.01). Immunohistochemistry using anti-human PDPN mAbs of RA and OA synovium (RA: **D–J**, OA: **K–Q**). Marked expression of PDPN was detected in the hyperplastic synovial lining layer and stromal fibroblasts and macrophages of RA (**D**: NZ-1, **E**: LpMab-3, **F**: LpMab-7, **G**: LpMab-10, **H**: LpMab-12, **I**: LpMab-13, **J**: LpMab-17). PDPN was modestly observed in the superficial lining layer and slightly in the macrophages and fibroblasts of the sublining stroma of OA (**K**: NZ-1, **L**: LpMab-3, **M**: LpMab-10, **O**: LpMab-12, **P**: LpMab-13, **Q**: LpMab-17). mAb, monoclonal antibody; OA, osteoarthritis; PDPN, podoplanin; RA, rheumatoid arthritis.

(Fig. 1K–Q). Immunofluorescence showed cellular colocalization of NZ-1 in CD68⁺ macrophage-like type A lining cells and infiltrating macrophages of the stroma (Fig. 2A–D), and in CD248⁺ fibroblast-like type B lining cells, stromal fibroblasts were observed (Fig. 2E–H). Moreover, CD68⁺ and CD248⁺ cells were observed in the inflamed synovial lining layer of RA (Fig. 2I–L), but only in the superficial lining layer of OA (data not shown). Similarly, colocalization of LpMab-3, LpMab-7, LpMab-10, LpMab-12, LpMab-13, and LpMab-17 in CD68⁺ macrophage-like type A lining cells (Fig. 2M–R) and those in CD248⁺ fibroblast-like type B lining cells were observed (Fig. 2S–X).

Evaluation of immunoreactivity using BZ H3C showed that LpMab-12 showed the highest score and was significantly higher than that of NZ-1, LpMab-3, and LpMab-17 in RA (NZ-1: 28.8% \pm 5.6%, LpMab-3: 29.5% \pm 7.6%, LpMab-17: 31.5% \pm 6.7%, LpMab-10: 30.1% \pm 9.9%, LpMab-12: 41.3% \pm 6.6%, LpMab-13: 37.5% \pm 7.9%, LpMab-17: 30.4% \pm 7.4%) (Fig. 3A). Similarly, LpMab-12 had the highest score in OA. In contrast to RA, the difference was not statistically

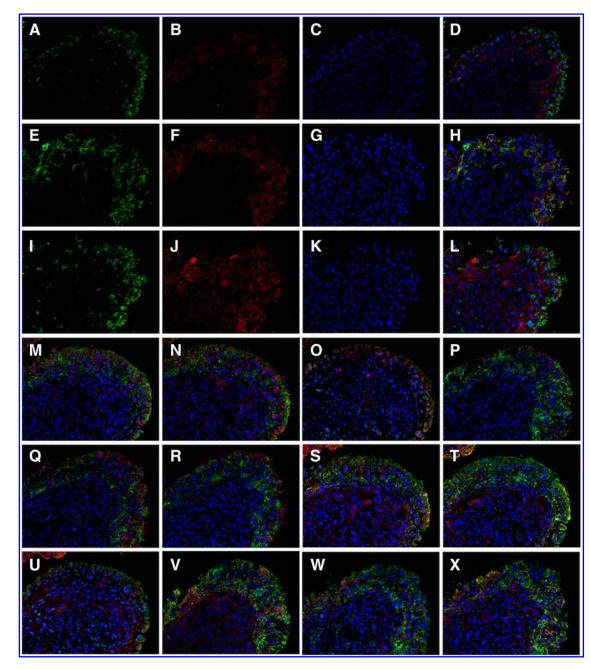

FIG. 2. Immunohistochemical analysis. Double-immunofluorescence staining of CD68 for macrophage (A, I), CD248 for fibroblast (E, J), NZ-1 for PDPN (B, F), and DAPI for nuclei (C, G, K) was performed to reveal colocalizations of CD68/NZ-1 (D), CD248/NZ-1 (H), or CD68/CD248 (L) with yellow color in overlays. Double-immunofluorescence staining of CD68 and LpMab-3 (M), LpMab-7 (N), LpMab-10 (O), LpMab-12 (P), LpMab-13 (Q), and LpMab-17 (R). Green for PDPN, red for CD68, and blue for nuclei. Double-immunofluorescence staining of CD248 and LpMab-3 (S), LpMab-7 (T), LpMab-10 (U), LpMab-12 (V), LpMab-13 (W), and LpMab-17 (X). Green for PDPN, red for CD248, and blue for nuclei.

FIG. 3. The result of evaluation of immunoreactivity using BZ H3C Hybrid Cell Count Software. (A) LpMab-12 has the highest score, which was significantly higher than that of NZ-1, LpMab-3, and LpMab-17 in RA (p < 0.05). (B) LpMab-12 has the highest score, but the difference was not statistically significant in OA.

significant in OA (NZ-1: 29.3%±5.6%, LpMab-3: 25.4%±7.5%, LpMab-7: 28.6%±7.4%, LpMab-10: 24.9%±9.5%, LpMab-12: 36.3%±8.5%, LpMab-13: 28.9%±10.5%, and LpMab-17: 33.8%±7.1%) (Fig. 3B).

Discussion

To the best of our knowledge, this was the first comparative study of PDPN stainability in RA and OA synovium using an anti-hPDPN mAb panel. We demonstrated that LpMab-12 was the most stainable anti-hPDPN mAb for inflamed synovial lining layer of RA patients in immunohistochemistry. Boilard et al. demonstrated that platelets play an important role in the pathophysiology of inflammatory arthritis.⁽³¹⁾ Semple et al. proposed that platelets may contribute to the acceleration of the joint destruction in patients with inflammatory arthritis, such as RA.⁽³²⁾ Platelet aggregation stimulating (PLAG) domain is an important site for hPDPN on its function of platelet aggregation.⁽³³⁾ PLAG domain locates on 29-54 amino acid of hPDPN.⁽³⁴⁾ The minimum epitope of NZ-1, LpMab-3, LpMab-7, LpMab-10, LpMab-12, LpMab-13, and LpMab-17 was Met43-Asp49, Thr76-Glu81, Alg79-Leu83, Glu33-Gly45, Asp49-Pro53, Ala42-Asp49, and Gly77-Asp82 of hPDPN, respectively.⁽²⁰⁻²⁵⁾ In particular, LpMab-12 detects the glycosylation on Thr52 of hPDPN.⁽²³⁾ It was reported that sialylated *O*-glycan on Tnr52 was required for the platelet aggregating activity of hPDPN.^(34,35) The reason of superiority of LpMab-12 in immunohistochemistry for synovial tissues may be derived from its interaction with platelets which plays an important role in inflammatory synovitis.

In this study, anti-hPDPN mAbs, including NZ-1, LpMab-3, LpMab-7, LpMab-10, LpMab-12, LpMab-13, and LpMab-17, showed immunoreactivity in inflamed the hyperplastic synovial lining layer of RA tissues. In contrast to previous reports, our results showed that PDPN was also observed in OA synovial tissues. Ekwall et al. reported that synovium in OA patients were predominantly PDPN-negative, and immunohistochemistry staining scores of PDPN in RA was significantly higher than OA.⁽¹⁰⁾ In their report, D2-40 (mouse IgG₁) was used as anti-PDPN antibody.⁽¹⁰⁾ The difference for the binding affinity of D2-40, NZ-1, LpMab-3, LpMab-7, LpMab-10, LpMab-12, LpMab-13, and LpMab-17 may lead to the discrepancy of immunohistochemistry. However, in primary cultured fibroblast-like synoviocytes, average PDPN expression was similar in RA and OA $(52\% \pm 24\%$ and $64\% \pm 6\%$, respectively).⁽¹⁰⁾ In addition, the reason for the difference of positivity of PDPN between RA and OA among surgically resected fibroblast-like synoviocytes and cultured fibroblast-like synoviocytes was not still elucidated. In contrast to in-vivo, cellular activity of fibroblasts may be altered, leading to the increased expression of PDPN in culture conditions. Further investigation is necessary to clarify the discrepancy between in -vivo and in -vitro.

The synovial lining layer is mainly constituted by macrophage-like type A lining cells and fibroblast-like type B lining cells.⁽³⁶⁾ Kerrigan et al. reported that PDPN was expressed on thioglycolate-elicited inflammatory peritoneal macrophages and lipopolysaccharide-treated RAW264.7 macrophages, but not bone marrow-derived macrophages, alveolar macrophages, and peritoneal macrophages.⁽³⁷⁾ Croft et al. reported that PDPN was expressed predominately on the lining layer of the synovium, but was seen only on a small number of cells within the sublining layer, whereas CD248 was superiorly expressed in the sublining fibroblasts.⁽³⁸⁾ Conversely, our results showed that CD248 was clearly positive in synovial lining cells (Fig. 2B). It is possible that the difference between Croft's study and ours with respect to grade of inflammation of synovitis or drugs used at the time of tissue sampling affected the location of CD248-positive cells and their immunoreactivity.

Clinically, 20%–40% of RA patients using biologics are still resistant to the treatment.^(18,19) Del Rey et al. reported that there was a strong association between PDPN expression and synovial lymphoid neogenesis in RA synovium, which was reduced after anti-TNF-alpha therapy.⁽³⁹⁾ Thus, PDPN has been suggested as one of the biomarkers for treatment-resistant inflammatory synovitis, because its expression correlated with local inflammatory grading of the synovitis in groups with biologics or cDMARDs by immunohistochemical analyses using NZ-1.⁽¹⁸⁾ Dakin et al. reported PDPN was increased in diseased compared to healthy tendon tissues and cells, thus concluding that stromal fibroblast activation is a potential therapeutic target in the chronic inflammation.⁽⁴⁰⁾ Mechanisms of antibody drugs are as follows; activation of antibody-dependent cellular cytotoxicity (ADCC) or complement-dependent cytotoxicity (CDC), blocking of signal transduction by

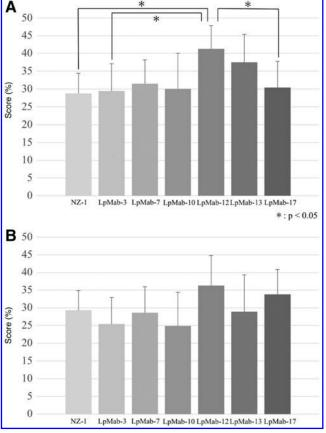

PODOPLANIN IN RHEUMATOID ARTHRITIS

means of binding to the receptor, and antibody drug conjugates (ADCs).^(41–44) Because RA is an inflammatory disease, not a malignant neoplastic disease, blocking signal transduction or ADCs for abrogation of the activation of inflammatory cascade of synovium may be suitable rather than ADCC or CDC. In our study, LpMab-12 was the most stainable anti-hPDPN antibody in RA synovitis. PDPN, especially LpMab-12, seems not only to be a promising biomarker for inflammatory arthritis both in RA and OA but also may have the potential of being a therapeutic target in RA synovitis by blocking signal transduction or ADCs for suppressing inflammation. Further investigation on PDPN as a therapeutic target molecule for antirheumatic drug is mandatory.

Inflammatory synovium generates proinflammatory mediators, which act as cartilage-degrading factors such as matrix metalloproteinases, tumor necrosis factor, interleukin-1 (IL-1), IL-6, prostaglandin E2, and nitric oxide.^(45–48) Inhibition of the cell activation in inflammatory synovial tissues by anti-hPDPN mAbs may have the potential to protect joint destruction leading to the loss of daily function in arthritic patients.

Recently, OA has been reported to be an inflammatory joint disease.⁽⁴⁹⁾ In early OA, synovial tissue demonstrated the features of inflammation such as lining layer hyperplasia, CD68⁺ macrophage infiltration, and vascular proliferation.⁽⁵⁰⁾ Synovitis had relationships with not only pain but also physical function in knee OA patients.⁽⁵¹⁾ A recent study of 514 patients without radiographic knee OA revealed that joint effusion and synovitis predicted cartilage loss in the future.⁽⁵²⁾ In our study, immunoreactivity of PDPN was observed in the lining layer of OA synovium, which was a small number of RA. Thus, PDPN may be also one of therapeutic targets in inflammatory OA synovial tissue as well as in active and/or treatment-resistant RA synovitis.

There are three limitations in this study. First, the study populations were relatively small. LpMab-12 may have a statistically higher score of PDPN positivity in OA synovium from larger samples. Second, synovial samples in this study were collected from joint surgery, which was done for terminally destructive joints. Therefore, it was not possible to compare PDPN expression in early-stage inflamed joint and severe inflamed joint of RA patients. Third, it is likely that steroids may influence PDPN positivity and function in the inflamed synovial lining layer. In fact, 72.7% of patients in this study used oral steroids at the time of tissue sampling. Comparative analyses between steroids naive and steroids user are anticipated.

In conclusion, PDPN was expressed in inflammatory lining cells and sublining stroma of RA and OA synovium. In the seven anti-hPDPN antibodies examined, LpMab-12 was the most stainable antibody for PDPN in RA synovitis. Thus, LpMab-12 has a possible and promising specific biomarker for evaluating synovitis in RA and inflammatory OA. Furthermore, additional analyses of LpMab-12 for the therapeutic target of treatment resistance inflammatory arthritis are required.

Acknowledgments

We sincerely thank Ms. Eiko Saito for her skillful technical support for immunohistochemistry. This work was supported, in part, by the Basic Science and Platform Technology Program for Innovative Biological Medicine from Japan Agency for Medical Research and Development, AMED (Y.K.) and by Platform Project for Supporting Drug Discovery and Life Science Research (Basis for Supporting Innovative Drug Discovery and Life Science Research, BINDS) from AMED (Y.K.).

Author Disclosure Statement

Y.K. received research funding from Ono Pharmaceutical Co., Ltd. The other authors have no conflicts of interest.

References

- Ugorski M, Dziegiel P, and Suchanski J: Podoplanin—A small glycoprotein with many faces. Am J Cancer Res 2016;15:370–386.
- Breiteneder-Geleff S, Matsui K, Soleiman A, Meraner P, Poczewski H, Kalt R, Schaffner G, and Kerjaschki D: Podoplanin, novel 43-kd membrane protein of glomerular epithelial cells, is down-regulated in puromycin nephrosis. Am J Pathol 1997;151:1141–1152.
- 3. Ramirez MI, Millien G, Hinds A, Cao Y, Seldin DC, and Williams MC: T1 alpha, a lung type I cell differentiation gene, is required for normal lung cell proliferation and alveolus formation at birth. Dev Biol 2003;256:61–72.
- 4. Breiteneder-Geleff S, Soleiman A, Kowalski H, Horvat R, Amann G, Kriehuber E, Diem K, Weninger W, Tschachler E, Alitalo K, and Kerjaschki D: Angiosarcomas express mixed endothelial phenotypes of blood and lymphatic capillaries: Podoplanin as a specific marker for lymphatic endothelium. Am J Pathol 1999;154:385–394.
- Schacht V, Dadras SS, Johnson LA, Jackson DG, Hong YK, and Detmar M: Up regulation of the lymphatic marker podoplanin, a mucin-type transmembrane glycoprotein, in human squamous cell carcinomas and germ cell tumors. Am J Pathol 2005;166:913–921.
- Mishima K, Kato Y, Kaneko MK, Nishikawa R, Hirose T, and Matsutani M: Increased expression of podoplanin in malignant astrocytic tumors as a novel molecular marker of malignant progression. Acta Neuropathol 2006;111:483–488.
- Kaneko MK, Oki H, Ogasawara S, Takagi M, and Kato Y: Anti-podoplanin monoclonal antibody LpMab-7 detects metastatic lesions of osteosarcoma. Monoclon Antib Immunodiagn Immunother 2015;34:154–161.
- 8. Dang Q, Liu J, Li J, and Sun Y: Podoplanin: A novel regulator of tumor invasion and metastasis. Med Omcol 2014;31:24.
- Kato Y, Kaneko MK, Kunita A, Ito H, Kameyama A, Ogasawara S, Matsuura N, Hasegawa Y, Suzuki-Inoue K, Inoue O, Ozaki Y, and Narimatsu H: Molecular analysis of the pathophysiological binding of the platelet aggregationinducing factor podoplanin to the C-type lectin-like receptor CLEC-2. Cancer Sci 2008;99:54–61.
- Ekwall AK, Eisler T, Anderberg C, Jin C, Karlsson N, Brisslert M, and Bokarewa MI: The tumour-associated glycoprotein podoplanin is expressed in fibroblast-like synoviocytes of the hyperplastic synovial lining layer in rheumatoid arthritis. Arthritis Res Ther 2011;13:R40.
- 11. Smolen JS, Aletaha D, and Mcinees IB: Rheumatoid arthritis. Lancet 2016;22:2023–2038.
- 12. Keystone EC, Smolen J, and van Riel P: Developing an effective treatment algorithm for rheumatoid arthritis. Rheumatology 2012;51:48–54.

- 13. Smolen JS, Landewe R, Breedveld FC, Dougados M, Emery P, Gaujoux-Viala C, Gorter S, Knevel R, Nam J, Schoels M, Aletaha D, Buch M, Gossec L, Huizinga T, Bijlsma JW, Burmester G, Combe B, Cutolo M, Gabay C, Gomez-Reino J, Kouloumas M, Kvien TK, Martin-Mola E, McInnes I, Pavelka K, van Riel P, Scholte M, Scott DL, Sokka T, Valesini G, van Vollenhoven R, Winthrop KL, Wong J, Zink A, and van der Heijde D: EULAR recommendations for the management of rheumatoid arthritis with synthetic and biological disease-modifying antirheumatic drugs. Ann Rheum Dis 2010;69:964–975.
- 14. An Y, Liu T, He D, Wu L, Li J, Liu Y, Bi L, Zhou B, Lin C, He L, Liu X, Li X, Yang N, Zhang Z, Song H, Wei W, Liu J, Bi Y, and Li Z: The usage of biological DMARDs and clinical remission of rheumatoid arthritis in China: A realworld large scale study. Clin Rheumatol 2017;36:35–43.
- 15. Burmester GR, and Pope JE: Novel treatment strategies in rheumatoid arthritis. Lancet 2017;10:2338–2348.
- 16. Iannone F, Sinigaglia L, Favalli EG, Sarzi-Puttini P, Atzeni F, Caporali R, Codullo V, Ferraccioli G, Gremese E, Carletto A, Giollo A, Govoni M, Bergossi F, Galeazzi M, Cantarini L, Salaffi F, Di Carlo M, Bazzani C, Pellerito R, Sebastiani M, Ramonda R, and Lapadula G: Drug survival of adalimumab in patients with rheumatoid arthritis over 10 years in the real-world settings: High rate remission together with normal function ability. Clin Rheumatol 2016; 35:2649–2656.
- 17. Thorne C, Bensen WG, Choquette D, Chow A, Khraishi M, Atkins CJ, Kelsall JT, Lehman AJ, Shawi M, Khalil H, Nantel F, Rampakakis E, Sampalis JS, and Otawa S: Effectiveness and safety of infliximab in rheumatoid arthritis: Analysis from a Canadian multicenter prospective observational registry. Arthritis Care Res 2014;66:1142–1151.
- 18. Takakubo Y, Oki H, Naganuma Y, Sasaki K, Sasaki A, Tamaki Y, Suran Y, Konta T, and Takagi M: Distribution of podoplanin in synovial tissues in rheumatoid arthritis patients using biologic or conventional disease-modifying anti-rheumatic drugs. Curr Rheumatol Rev 2017;13:72–78.
- Cuppen BV, Welsing PM, Sprengers JJ, Bijisma JW, Marijnissen AC, van Laar JM, Lafeber FP, and Nair SC: Personalized biological treatment for rheumatoid arthritis: A systematic review with a focus on clinical applicability. Rheumatology (Oxford) 2016;55:826–839.
- Oki H, Ogasawara S, Kaneko MK, Takagi M, Yamauchi M, and Kato Y: Characterization of monoclonal antibody LpMab-3 recognizing sialylated glycoprotein of podoplanin. Monoclon Antib Immunodiagn Immunother 2015;34: 44–50.
- 21. Oki H, Kaneko MK, Ogasawara S, Tsujimoto Y, Liu X, Sugawara M, Takakubo Y, Takagi M, and Kato Y: Characterization of monoclonal antibody LpMab-7 recognizing non-PLAG domain of podoplanin. Monoclon Antib Immunodiagn Immunother 2015;34:174–180.
- 22. Ogasawara S, Oki H, Kaneko MK, Hozumi Y, Liu X, Honma R, Fujii Y, Nakamura T, Goto K, Takagi M, and Kato Y: Development of monoclonal antibody LpMab-10 recognizing non-glycosylated PLAG1/2 domain Thr34 of human podoplanin. Monoclon Antib Immunodiagn Immunother 2015;34:318–326.
- 23. Kato Y, Ogasawara S, Oki H, Goichberg P, HonmaR, Fujii Y, and Kaneko MK: LpMab-12 established by CasMab technology specifically detects sialylated O-glycan on Thr52 of platelet aggregation-stimulating domain of human podoplanin. PLoS One 2016;11:e0152912.

- Ogasawara S, Kaneko MK, Honma R, Oki H, Fujii Y, Takagi M, Suzuki H, and Kato Y: Establishment of mouse monoclonal antibody LpMab-13 against human podoplanin. Monoclon Antib Immunodiagn Immunother 2016;35: 156–162.
- 25. Kato Y, Ogasawara S, Oki H, Honma R, Takagi M, Fujii Y, Nakamura T, Saidoh N, Kanno H, Umetsu M, Kamata S, Kubo H, Yamada M, Sawa Y, Morita K, Harada H, Suzuki H, and Kaneko MK: Novel monoclonal antibody LpMab-17 developed by CasMab technology distinguished human podoplanin from monkey podoplanin. Monoclon Antib Immunodiagn Immunother 2016;35:109–116.
- 26. Arnett FC, Edworthy SM, Bloch DA, McShane DJ, Fries JF, Cooper NS, Healey LA, Kaplan SR, Liang MH, Luthra HS, Medsger TA, Mitchell DM, Neustadt DH, Pinals RS, Schaller JG, Sharp JT, Wilder RL, and Hunder GG: The American Rheumatism Association 1987 revised criteria for the classification of rheumatoid arthritis. Arthritis Rheum 1988;31:315–324.
- 27. Aletaha D, Neogi T, Silman AJ, Funovits J, Felson DT, Bingham CO 3rd, Birnbaum NS, Burmester GR, Bykerk VP, Cohen MD, Combe B, Costenbader KH, Dougados M, Emery P, Ferraccioli G, Hazes JM, Hobbs K, Huizinga TW, Kavanaugh A, Kay J, Kvien TK, Laing T, Mease P, Ménard HA, Moreland LW, Naden RL, Pincus T, Smolen JS, Stanislawska-Biernat E, Symmons D, Tak PP, Upchurch KS, Vencovsky J, Wolfe F, and Hawker G: 2010 rheumatoid arthritis classification criteria: An American College of Rheumatology/European League Against Rheumatism collaborative initiative. Ann Rheum Dis 2010;69:1580–1588.
- Krenn V, Morawietz L, Burmester GR, Kinne RW, Mueller-Ladner U, Muller B, and Haupl T: Synovitis score: Discrimination between chronic low-grade and high-grade synovitis. Histopathology 2006;49:358–364.
- 29. MacFadyen JR, Haworth O, Robertson D, Hardie D, Webster MT, Morris HR, Panico M, Sutton-Smith M, Dell A, van der Geer P, Wienke D, Buckley CD, and Isacke CM: Endosialin (TEM1, CD248) is a marker of stromal fibroblasts and is not selectively expressed on tumour endothelium. FEBS Lett 2005;9:2569–2575.
- 30. Shimozawa A, Ono M, Takahara D, Tarutani A, Imura S, Masuda-Suzukake M, Higuchi M, Yanai K, Hisanaga SI, and Hasegawa M: Propagation of pathological α-synuclein in marmoset brain. Acta Neuropathol Commun 2017;5:12.
- Boilard E, Nigrovic PA, Larabee K, Watts GF, Coblyn JS, Weinblatt ME, Massarotti EM, Remold-O'Donnell E, Farndale RW, Ware J, and Lee DM: Platelets amplify inflammation in arthritis via collagen-dependent microparticle production. Science 2010;327:580–583.
- 32. Semple JW, Italiano JE Jr., and Freedman J: Platelets and immune continuum. Nat Rev Immunol 2011;11:264–274.
- 33. Kaneko MK, Kato Y, Kitano T, and Osawa M: Conservation of a platelet activating domain of Aggrus/podoplanin as a platelet aggregation-inducing factor. Gene 2006;378: 52–57.
- 34. Kaneko MK, Kato Y, Kameyama A, Ito H, Kuno A, Hirabayashi J, Kubota T, Amano K, Chiba Y, Hasegawa Y, Sasagawa I, Mishima K, and Narimatsu H: Functional glycosylation of human podoplanin: Glycan structure of platelet aggregation-inducing factor. FEBS Lett 2007;581: 331–336.
- Kato Y, Fujita N, Kunita A, Sato S, Kaneko M, Osawa M, and Tsuruo T: Molecular identification of Aggrus/Tlalpha

as a platelet aggregation-inducing factor expressed in colorectal tumors. J Biol Chem 2003;278:51599–51605.

- Firestein GS: Invasive fibroblast-like synoviocytes in rheumatoid arthritis. Passive responders or transformed aggressors? Arthritis Rheum 1996;39:1781–1790.
- Kerrigan AM, Navarro-Nuñez L, Pyz E, Finney BA, Willment JA, Watson SP, and Brown GD: Podoplaninexpressing inflammatory macrophages activate murine platelets via CLEC-2. J Thromb Haemost 2012;10:484– 486.
- 38. Croft AP, Naylor AJ, Marshall JL, Hardie DL, Zimmermann B, Turner J, Desanti G, Adams H, Yemm AI, Müller-Ladner U, Dayer JM, Neumann E, Filer A, and Buckley CD: Rheumatoid synovial fibroblasts differentiate into distinct subsets in the presence of cytokines and cartilage. Artiritis Res Ther 2016;18:270.
- 39. Del Rey MJ, Faré R, Izquierdo E, Usategui A, Rodríguez-Fernández JL, Suárez-Fueyo A, Cañete JD, and Pablos JL: Clinicopathological correlations of podoplanin (gp38) expression in rheumatoid synovium and its potential contribution to fibroblast platelet crosstalk. PLoS One 2014;9: e99607.
- 40. Dakin SG, Buckley CD, Al-Mossawi MH, Al-Mossawi MH, Hedley R, Martinez FO, Wheway K, Watkins B, and Carr AJ: Persistent stromal fibroblast activation is present in chronic tendinopathy. Arthritis Res Ther 2017;19:16.
- 41. Shuptrine CW, Surana R, and Weiner LM: Monoclonal antibodies for the treatment of cancer. Semin Cancer Biol 2012;22:3–13.
- 42. Glassman PM, and Balthasar JP: Mechanistic considerations for the use of monoclonal antibodies for cancer therapy. Cancer Biol Med 2014;11:20–23.
- Panowski S, Bhakta S, Raab H, Polakis P, and Junutula JR: Site-specific antibody drug conjugates for cancer therapy. MAbs 2014;6:34–45.
- 44. Rodgers KR, and Chou RC: Therapeutic monoclonal antibodies and derivatives: Historical perspectives and future directions. Biotechnol Adv 2016;34:1149–1158.
- 45. Marte-Pelletier J, Welsch DJ, and Pelletier JP: Metalloproteases and inhibitors in arthritic diseases. Best Pract Res Clin Rheumatol 2001;15:805–829.

- 46. Goldring MB, and Otero M: Inflammation in osteoarthritis. Curr Opin Rheumatol 2011;23:471–478.
- 47. Hügle T, and Geurts J: What drives osteoarthritis?— Synovial versus subchondral bone pathology. Rheumatology (Oxford) 2017;56:1461–1471.
- 48. Mathiessen A, and Conaghan PG: Synovitis in osteoarthritis: Current understanding with therapeutic implications. Arthritis Res Ther 2017;19:18.
- 49. Berenbaum F: Osteoarthritis as an inflammatory disease (osteoarthritis is not osteoarthrosis!). Osteoarthritis Cartilage 2013;21:16–21.
- 50. Benito MJ, Veale DJ, FitzGerald O, van den Berg WB, and Breshihan B: Synovial tissue inflammation in early and late osteoarthritis. Ann Rheum Dis 2005;64:1263–1267.
- 51. Sowers M, Karvonen-Gutierrez CA, Jacobson JA, Jiang Y, and Yosef M: Association of anatomical measures from MRI with radiographically defined knee osteoarthritis score, pain, and physical functioning. J Bone Joint Surg Am 2011;93:241–251.
- 52. Roemer FW, Guermazi A, Felson DT, Niu J, Nevitt MC, Crema MD, Lynch JA, Lewis CE, Torner J, and Zhang Y: Presence of MRI-detected joint effusion and synovitis increases the risk of cartilage loss in knees without osteoarthritis at 30-month follow-up: The MOST study. Ann Rheum Dis 2011;70:1804–1809.

Address correspondence to: Tomoto Suzuki Department of Orthopaedic Surgery Faculty of Medicine Yamagata University 2-2-2 Iida Nishi Yamagata 990-9585 Japan

E-mail: tomoto@med.id.yamagata-u.ac.jp

Received: September 25, 2017 Accepted: November 16, 2017